

# Foot and mouth disease - FMD



Salivation

S. Perl - Pathology KVI



Salivation and unnatural stance due to interdigital lesions (not visible in the picture)

S. Perl - Pathology KVI



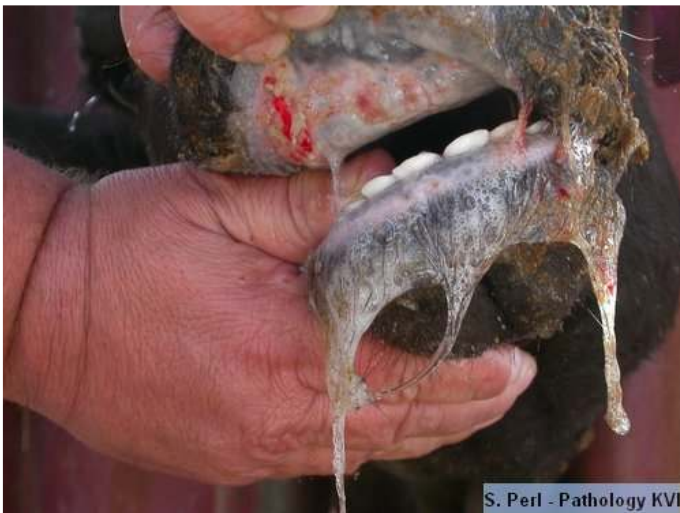

Salivation and a ruptured vesicle on the dental pad

S. Perl - Pathology KVI



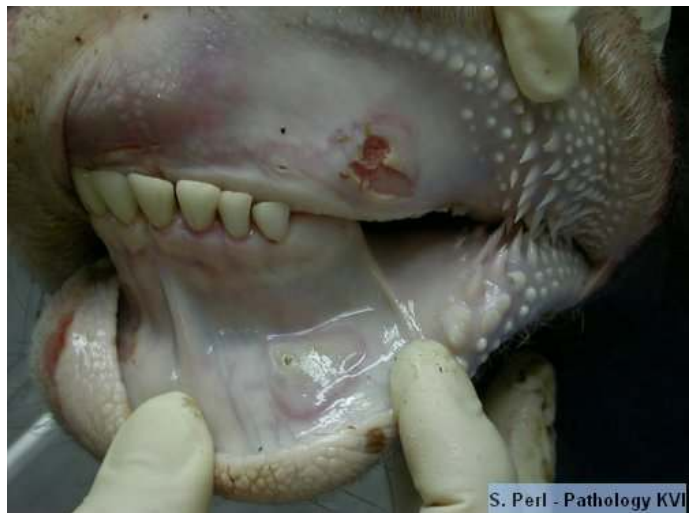

A vesicle on the lower lip and a ruptured vesicle on the dental pad

S. Perl - Pathology KVI



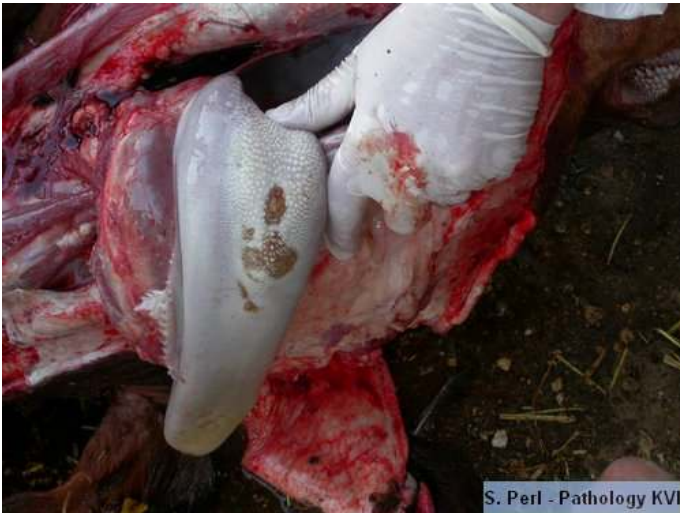

Ruptured vesicles on the dorsum of the tongue



Ruptured vesicles on the rumenal pillars



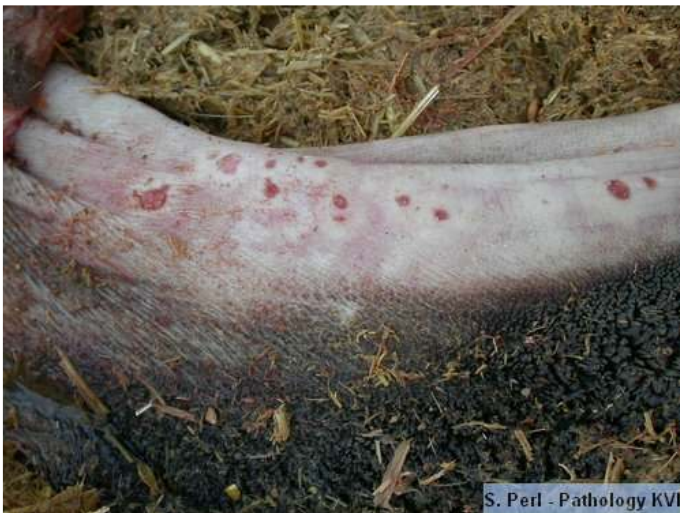

Ruptured vesicles on the rumenal pillars



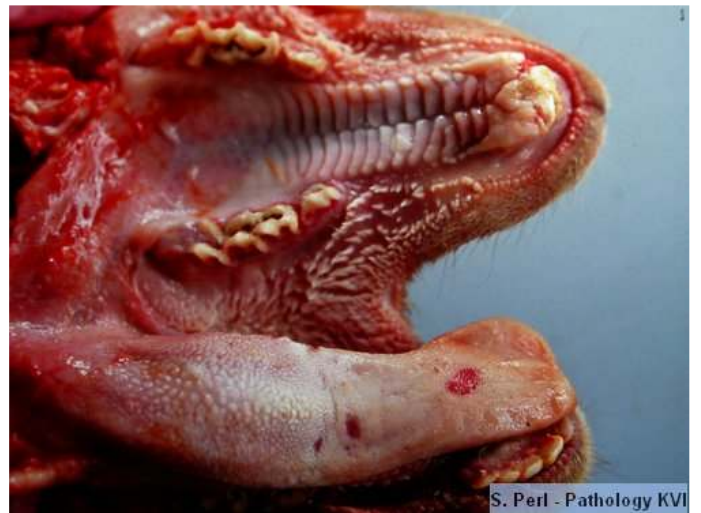

A large vesicle on the dental pad of a lamb and ruptured vesicles on the tongue