

## Torsion of the uterus in a pregnant ewe



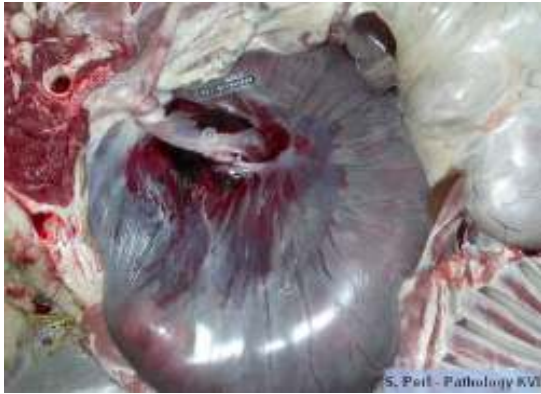

The rotation is at the level of the cervix



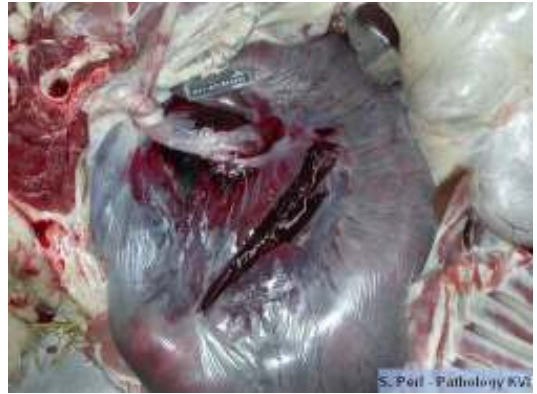

Congested and edematous uterine wall



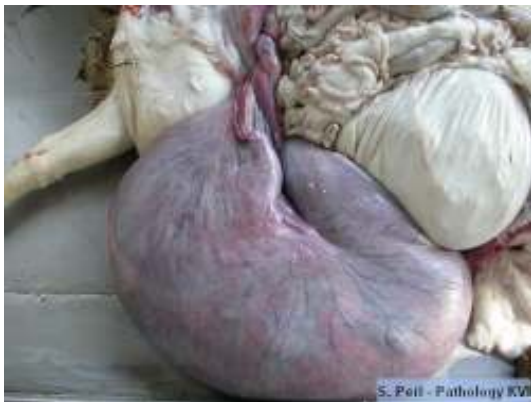

The rotation is at the level of the cervix



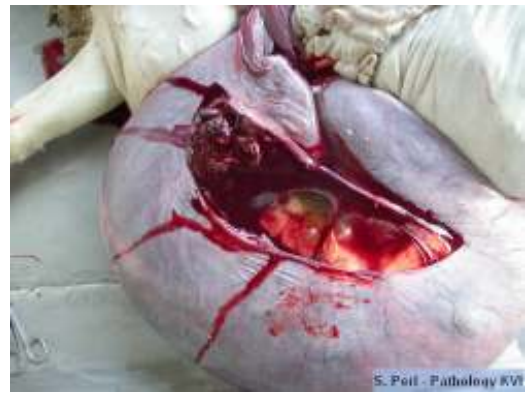

Opened uterus showing the fetus/lamb and bloody content



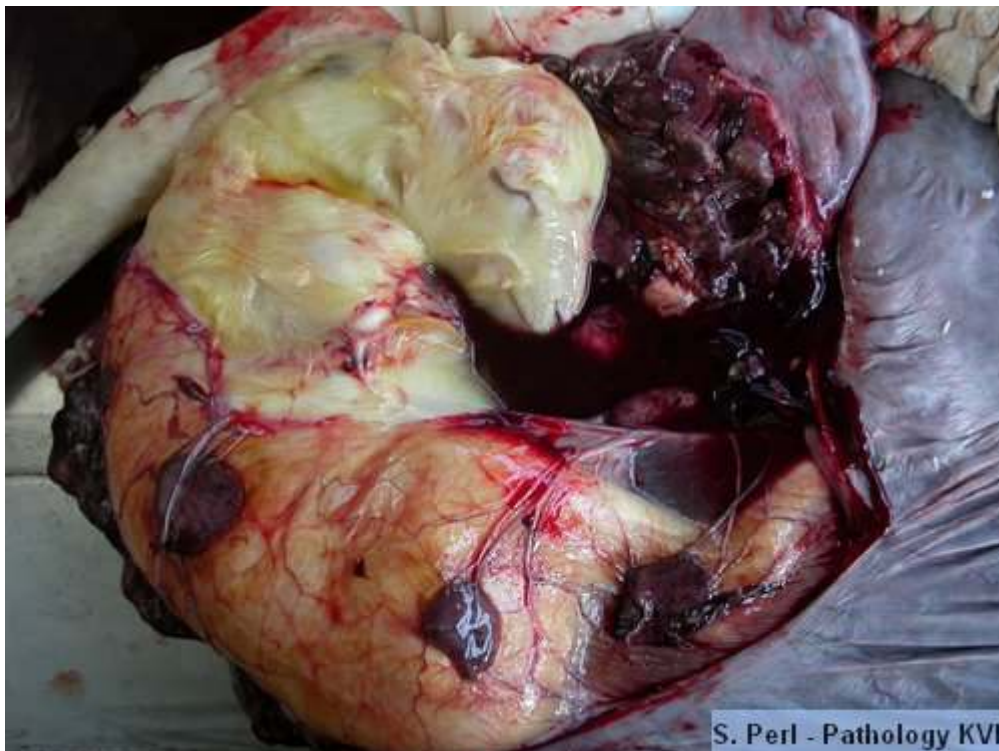

Opened uterus showing the fetus/lamb and bloody content